BANDI KOMURAIAH 06/09/2024 10:23:00

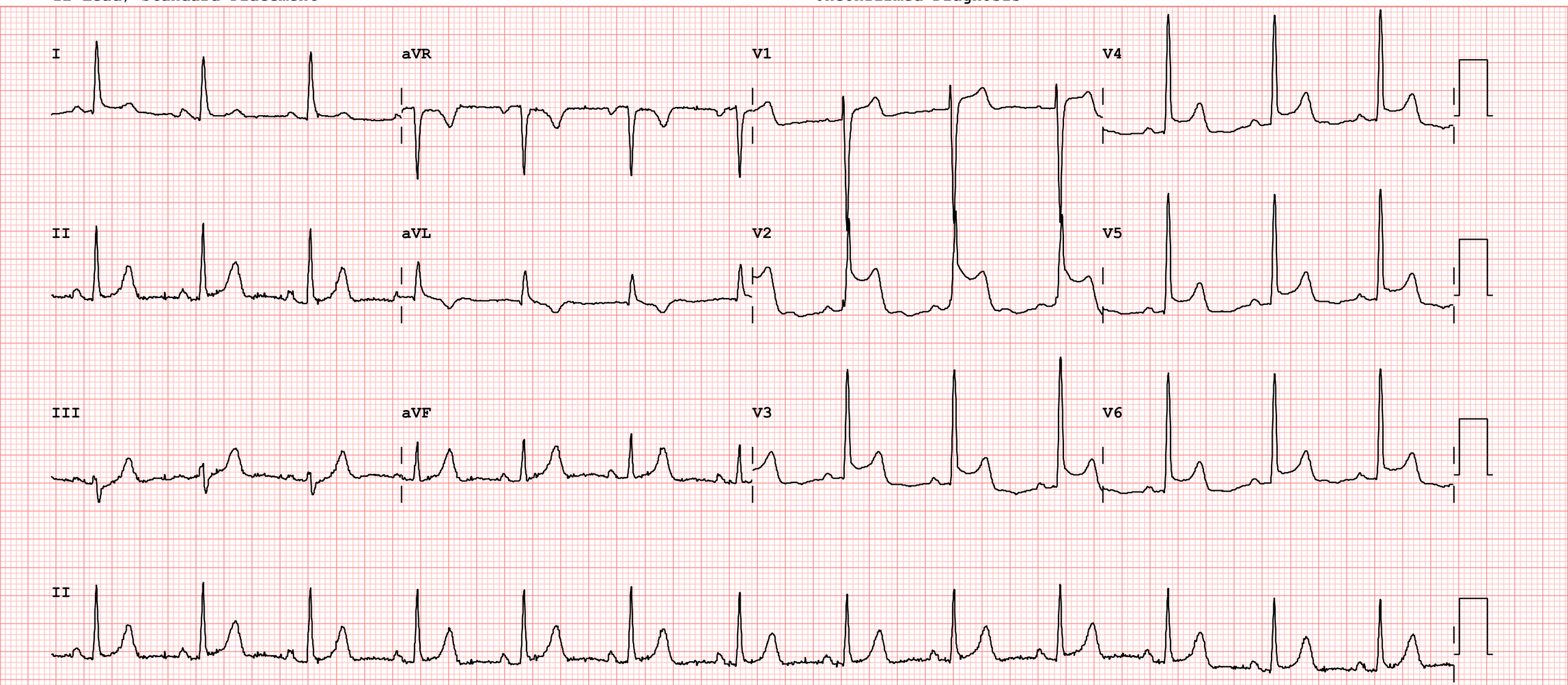
80 Years Male SRINIVASA HEART CENTRE,HNK,WGL.

Rate	79	. SINUS RHYTHM	normal P axis, V-rate 50- 99
RR	759	. CONSIDER LEFT VENTRICULAR HYPERTROPHY	(S V1/V2+R V5/V6) >3.50mV
PR	141	. LATERAL INFARCT, ACUTE (LAD)	ST >.10mV, V5 V6 I aVL
QRSD	76	. ANTERIOR ST ELEVATION, PROBABLY DUE TO LVH	ST >0.20 mV in V1-V4 & LVH
QT	347		
QTcB	398		
QTcF	380		
--AXIS--			
P	47		
QRS	29		
T	76		

- ABNORMAL ECG -

>>> Acute MI <<<

12 Lead; Standard Placement Unconfirmed Diagnosis



Device: Speed: 25 mm/sec Limb: 10 mm/mV Chest: 10.0 mm/mV F 60~ 0.15-150 Hz 100B CL P?